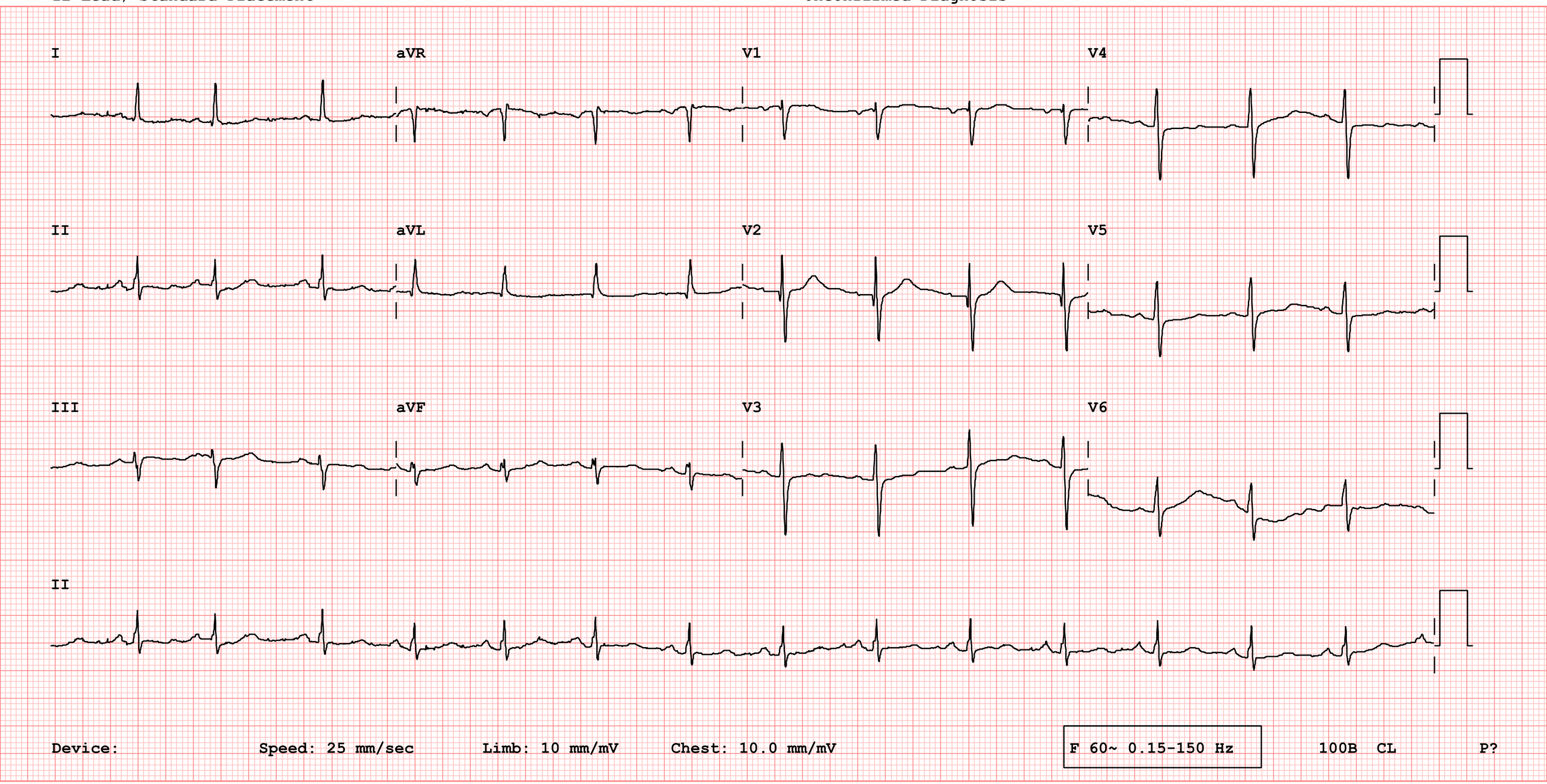
CHIMMA GATTAIAH 04/06/2024 12:10:26

71 Years Male SRINIVASA HEART CENTRE,HNK,WGL.

Rate	89	. SINUS RHYTHM.....normal P axis, V-rate 50- 99
RR	674	. ATRIAL PREMATURE COMPLEX.....SV complex w/ short R-R interval
PR	152	. BORDERLINE REPOL ABNORMALITY, LATERAL LEADS.....ST dep, T flat/neg, I aVL V5 V6
QRSD	90	. BASELINE WANDER IN LEAD(S) V2,V3,V4,V5,V6
QT	365	
QTcB	445	
QTcF	416	
--AXIS--		
P	61	
QRS	1	
T	71	

- BORDERLINE ECG -

12 Lead; Standard Placement Unconfirmed Diagnosis



Device: Speed: 25 mm/sec Limb: 10 mm/mV Chest: 10.0 mm/mV F 60~ 0.15-150 Hz 100B CL P?